

Content available at: https://www.ipinnovative.com/open-access-journals

Indian Journal of Obstetrics and Gynecology Research

MOINT WOLLD

Journal homepage: www.ijogr.org

Case Report

Pregnancy following Brown-Séquard syndrome: A rare case report

Shree Bharathi¹,*, Niveditha Jha¹, Sasirekha Rengaraj¹, Veena Ranjan¹





ARTICLE INFO

Article history:
Received 16-06-2021
Accepted 02-09-2021
Available online 26-11-2021

Keywords: Brown-Séquard syndrome Case report Hemicord myelitis Hemiparesis Pregnancy

ABSTRACT

Brown-Séquard syndrome is an incomplete spinal cord lesion characterized by hemisection injury of the cord. We present a case of pregnancy, delivery and postpartum course following this rare neurological condition. A 42-year-old woman presented with past history of idiopathic hemicord myelitis leading to right sided hemiplegia with decreased contralateral sensation of pain and temperature, consistent with Brown-Séquard syndrome, which was treated with steroids and Therapeutic Plasma Exchange. Thereafter, she had near-complete motor recovery and complete sensory recovery over the next 3months. Three years later, she presented to us at 37+2 weeks of gestation with residual hemiparesis with motor power grade of 4/5 in right upper and lower limbs. She underwent Caesarean section for breech presentation, which was done under general anaesthesia in view of prior spinal cord lesion. She was discharged for follow-up in Neurology outpatient clinic and physical rehabilitation. At follow up after 12 months of delivery, she had complete motor and sensory recovery. Management of spinal cord lesions in pregnancy and delivery requires specialist multidisciplinary care due to risk of medical and obstetric complications. This case demonstrates a rare scenario of a primigravida at term gestation with residual deficits of a past spinal cord lesion.

This is an Open Access (OA) journal, and articles are distributed under the terms of the Creative Commons Attribution-NonCommercial-ShareAlike 4.0 License, which allows others to remix, tweak, and build upon the work non-commercially, as long as appropriate credit is given and the new creations are licensed under the identical terms.

For reprints contact: reprint@ipinnovative.com

1. Introduction

Women with spinal cord lesions pose unique challenges during pregnancy. Improved rehabilitative care and advent of assisted reproductive techniques has increased the number of such patients presenting for obstetric care. Depending on the completeness of the spinal cord lesions, these patients maybe at higher risk for medical complications like urinary tract infections, venous thrombosis, pressure sores and autonomic dysreflexia (AD) and obstetric complications like preterm labour and higher rate of caesarean section. ^{1,2}

Brown-Séquard syndrome is an incomplete spinal cord lesion resulting from hemisection of the spinal cord. It presents with varying severity of ipsilateral motor

weakness and loss of pain and temperature sensation on the contralateral side.³ As it is a rare entity, there is very limited literature on management of patients with Brown Sequard syndrome in pregnancy with only 2 such cases reported so far.^{4,5}

We report a case of a 42-year-old woman at 37+2 weeks of pregnancy with residual hemiparesis from a nontraumatic Brown Sequard syndrome which had occurred 3 years ago. The patient underwent caesarean section in view of breech presentation and had an uneventful course in the hospital. She was advised postnatal thromboprophylaxis and outpatient Neurology follow-up with physical rehabilitation.

E-mail address: livelife.sb@gmail.com (S. Bharathi).

^{*} Corresponding author.

2. Case History

A 42-year-old primigravida presented to us at 37+2 weeks of gestation for safe confinement, having conceived after assisted reproduction using In Vitro Fertilization-Embryo transfer.

She had a history of Idiopathic hemicord myelitis presenting as Brown-Séquard syndrome with a C7 AIS scale A lesion (American Spinal Injury Association Impairment Scale) diagnosed on MRI, 3 years back. She had presented with a history of multiple episodes of vomiting following which there was a sudden onset right sided weakness and numbness over the left side of the body. Her bladder and bowel functions were normal. She did not have any history of trauma or medical comorbidities. On detailed neurological survey motor power was found to be of grade 0/5 in right upper and lower limb and there was reduced pain and temperature perception on the left side of the body below the level of lesion. The patient had spasticity with hyperreflexia and extensor plantar response on motor affected side. She was evaluated with a cervicodorsal MRI, which showed hyperintensity in cervical spinal cord from corticomedullary junction to the level of C6-C7, more towards the right side of the cord. Other differentials like cervical disc herniation, epidural hematoma, tumors and cystic diseases were ruled out on MRI. Cerebrospinal fluid (CSF) analysis ruled out infection as the cause.

She received Methyl Prednisolone pulse therapy and Therapeutic Plasma Exchange following which there was near complete recovery of neurological deficits over the next 3 months. She developed right femoral vein thrombosis for which she received therapeutic anti coagulation for 6 months. She followed up periodically for continued physical rehabilitation.

Three years after the neurological event, the patient conceived after assisted reproduction using In Vitro Fertilization-Embryo transfer using donor oocyte. She was booked and immunized in this pregnancy. Apart from the routine Iron, Calcium and Folic acid supplements she also received B complex vitamins. Routine antenatal care was given and fetal well-being was periodically monitored. Third trimester ultrasonograms and doppler measurements were found to be within normal limits. She received prophylactic low dose Aspirin from first trimester of pregnancy up to 37 weeks of gestation. She had no comorbidities or pregnancy related complications thus far.

She presented to us for the first time in this pregnancy at 37+2 weeks of gestation with residual right sided hemiparesis with muscle power of grade 4/5 in right upper and lower limbs. Deep tendon reflexes were normal. There was no sensory deficit. Obstetric evaluation revealed Breech presentation with reassuring fetal heart rate pattern.

A multidisciplinary team was consulted, consisting of a Maternal-fetal medicine specialist, Neurologist, Anaesthesiologist and Physical Medicine and Rehabilitation therapist. Patient was planned for an elective Caesarean section due to breech presentation with IVF pregnancy, under General anaesthesia. The section was uneventful and she delivered a healthy female baby. She was advised postnatal thromboprophylaxis with warfarin for a period of 6 weeks after delivery. She was asked to follow up regularly in outpatient clinic of Neurology department and to undergo regular physiotherapy. Postpartum period was uneventful. At 12 months of follow up after delivery, patient has no residual weakness and motor power is of the grade 5/5 on the right side, with normal reflexes. There is no sensory deficit on the opposite side. Figure 1 depicts the chronology of events that occurred in this patient.

3. Discussion

We report a case of a primigravida with past history of Brown-Séquard syndrome presenting at term gestation. Brown-Séguard syndrome is a type of incomplete spinal cord lesion characterized by hemisection of the cord, commonly in the cervical cord region.³ It presents with ipsilateral hemiplegia and contralateral anaesthesia. It is commonly of traumatic etiology. However, it can also occur due to non -traumatic causes like disc herniation, cervical spondylosis, tumors, multiple sclerosis, hematoma. infections and idiopathic transverse myelitis caused by infection-induced immune responses.³ The pure Brown-Séquard syndrome with hemisection of the cord is not often observed. A diverse clinical picture with features of hemisection syndrome and additional symptoms and signs is more common and this is known as Brown-Séquard-plus syndrome. Magnetic resonance imaging (MRI) is the modality of choice for evaluation of spinal pathology.⁶

Spinal cord lesions in pregnancy are considered high risk due to the various complications they may develop. Medical complications include urinary tract infections, pressure sores, reduced pulmonary reserve, venous thromboembolism, anaemia and autonomic dysreflexia. ^{1,7} Among these, urological complications like recurrent symptomatic lower urinary infections, pyelonephritis and urinary incontinence are the ones most frequently encountered during pregnancy. This can be attributed to neurogenic lower urinary tract dysfunction as a result of spinal cord injury. ²

Obstetric complications include preterm labour, increased rate of Caesarean section and malpresentation at term. A significant contributory factor for increased rate of caesarean section is the associated risk of malpresentation. This can be explained by laxity of abdominal wall muscles in women with higher spinal injuries. Bertschy et al reported a caesarean section rate as high as 69% in these women.²

Labour is a well-known trigger for autonomic dysreflexia and women with injuries above the level of T5 are at an increased risk. Intrapartum anaesthetic approach

ç
ä
gu
ж
d p
an
Эc
O
μ
ž
Ģ
quar
ģ
Š
Ϋ́Ü
5
Br
$_{\text{of}}$
ts
Ι
rep
se
ca
ģ
she
bli
bg
\geq
ns
10
ē
h pi
Ξ
3
case
our
) J(
ou c
SO
ari
ďu
,
Ö
;
Table
<u>Ta</u>
. ¬

Author (Reference number)	Age (years)	Motor	Clinical Features Sensory	Autonomic	Level of lesion	Etiology	Intervention	Follow up of BSS	Timeline of Pregnancy	Pregnancy and Puerperium
Mahieu et al ⁴ 1994	26	Right hemiparesis	Decreased sensitivity to pain and temperature	None	C3-T1	Spontaneous Epidural Hematoma	Surgical decompression	Complete recovery 48 hours after surgery	BSS at 30 weeks of gestation	Concurrent Caesarean section with successful outcome
Liu et al ⁵ 2013	33	Right hemiparesis	Decreased sensitivity to pain and temperature	Hypogalactia	C4 AIS D	Trauma	Physical rehabilitation	Partial recovery over 4 years	4 years after BSS	Uneventful delivery; Residual autonomic dysfunction in the form of Hypogalactia
Our patient 2021	42	Right hemiplegia	Decreased sensitivity to pain and temperature	None	C6-C7 AIS A	Idiopathic hemicord myelitis	Steroids, Therapeutic Plasma exchange	Complete recovery over 4 years	3 years after BSS	Caesarean section with successful outcome

Note: 1. AIS - American Spinal Injury Association Impairment Scale 2. BSS- Brown-Séquard syndrome

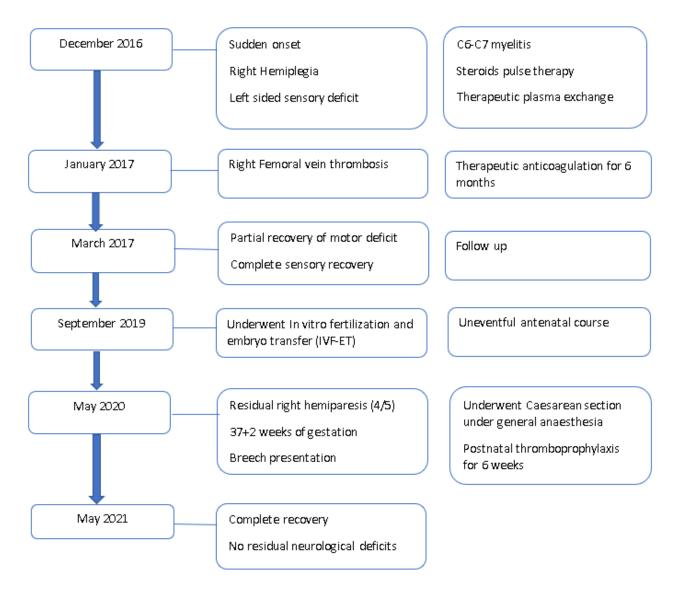

Fig. 1: Timeline of events

revolves around managing autonomic dysreflexia and the technical challenges of providing neuraxial anaesthesia. Epidural anaesthesia has been demonstrated to be effective in reducing AD in labouring women. However, the exact incidence of autonomic dysreflexia in Brown Sequard Syndrome is not available in literature. Due to incompleteness of the lesion, autonomic pathways are unlikely to be disrupted. How the service of the lesion in the service of the service of

The mode of delivery and choice of anaesthesia need to be decided on a case-to-case basis taking into account the severity and type of spinal cord lesion and anticipated complications. In our case, after multidisciplinary discussion, we opted for caesarean section under general anaesthesia considering the patient's obstetric (elderly primigravida, IVF pregnancy and breech presentation) and neurological background (residual hemiparesis).

There is insufficient evidence in literature on the effects of pregnancy on neurological status in Brown-Séquard syndrome. Mahieu et al. reported a case of spontaneous cervical extradural hematoma causing Brown-Séquard syndrome in a pregnant woman. She underwent caesarean section and immediate spinal surgical decompression following which there was complete neurological recovery within 48 hours. Liu et al. reported another case of a patient with a past Brown-Séquard syndrome who had an uncomplicated pregnancy and delivery but presented with lack of lactation on the affected side due to residual autonomic dysfunction. Table 1 summarizes the events described in the above two case reports in comparison to

Treatment of Brown-Séquard syndrome primarily consists of physical therapy and rehabilitation. Management

also includes treatment of the cause and prevention of complications. Steroids have a limited role in treatment except in immune mediated spinal pathology. Brown-Séquard syndrome requires long term neurological follow-up. But it has an excellent prognosis with 99% eventual functional recovery.³

4. Conclusion

Pregnancy in patients with Brown-Séquard syndrome is rarely encountered in routine obstetric practice. However, the implications of this condition on pregnancy, childbirth and puerperium can be diverse. Our case highlights the need for a multidisciplinary planned approach for management of such patients. Further studies with a greater number of patients are needed to optimize obstetric care in patients with Brown-Séquard syndrome.

5. Source of Funding

None.

6. Conflict of Interest

The authors declare no conflict of interest.

References

- Obstetric Management of Patients with Spinal Cord Injuries [Internet]. [cited 2021 Jun 14]. Available from: https://www.acog. org/en/clinical/clinical-guidance/committee-opinion/articles/2020/ 05/obstetric-management-of-patients-with-spinal-cord-injuries.
- Bertschy S, Bostan C, Meyer T, Pannek J. Medical complications during pregnancy and childbirth in women with SCI in Switzerland. Spinal Cord. 2016;54(3):183–7.
- Shams S, Arain A. Brown Sequard Syndrome. In: StatPearls [Internet]. Treasure Island (FL): StatPearls Publishing; 2021 [cited 2021 Jun 14]. Available from: http://www.ncbi.nlm.nih.gov/books/NBK538135/.

- Mahieu X, Kridelka F, Pintiaux A, Hans P, Brichant JF, Born J, et al. Spontaneous cervical extradural hematoma in a pregnant woman. J Gynecol Obstet Biol Reprod. 1994;23(1):99–102.
- Liu N, Krassioukov AV. Postpartum hypogalactia in a woman with Brown-Séquard-plus syndrome: a case report. Spinal Cord. 2013;51(10):794–800.
- Scotti G, Gerevini S. Diagnosis and differential diagnosis of acute transverse myelopathy. The role of neuroradiological investigations and review of the literature. *Neurol Sci Off J Ital Neurol Soc Ital Soc Clin Neurophysiol*. 2001;22(2):69–73.
- Robertson K, Dawood R, Ashworth F. Vaginal delivery is safely achieved in pregnancies complicated by spinal cord injury: a retrospective 25-year observational study of pregnancy outcomes in a national spinal injuries centre. BMC Pregnancy Childbirth. 2020;20(1):56.
- 8. Crosby E, St-Jean B, Reid D, Elliott RD. Obstetrical anaesthesia and analgesia in chronic spinal cord-injured women. *Can J Anaesth*. 1992;39(5):487–94.
- Petsas A, Drake J. Perioperative management for patients with a chronic spinal cord injury. BJA Educ. 2015;15(3):123–30.
- Nandi J, Chowdhery A. Autonomic Dyreflexia in Case of Brown Sequerd Syndrome - Research Paper. Int J Sci Res. 2016;5(4):10–12.

Author biography

Shree Bharathi, Senior Resident https://orcid.org/0000-0003-3461-9517

Niveditha Jha, Assistant Professor

Sasirekha Rengaraj, Additional Professor

Veena Ranjan, Professor

Cite this article: Bharathi S, Jha N, Rengaraj S, Ranjan V. Pregnancy following Brown-Séquard syndrome: A rare case report. *Indian J Obstet Gynecol Res* 2021;8(4):572-576.