Content available at: https://www.ipinnovative.com/open-access-journals

Indian Journal of Obstetrics and Gynecology Research

Journal homepage: www.ijogr.org

Case Report Laparoscopic metroplasty for bicornuate uterus – A case report

Lakshmi Subburaj^{1,*}, K Rajkumar¹

¹Dept. of Obstetrics and Gynecology, NTC Hospitals, Madurai, Tamil Nadu, India



ARTICLE INFO

Article history:

Received 11-09-2020

Accepted 16-03-2021

ABSTRACT

Bicornuate uterus is a type of mullerian duct anomaly which is responsible for recurrent spontaneous first trimester abortions. They are best managed surgically using Strassman's metroplasty. We present a case of recurrent spontaneous abortions which was diagnosed as bicornuate uterus. We performed a laparoscopic metroplasty which was successful and did not encounter complications like adhesions or hemorrhage. The advantages of laparoscopic metroplasty outweighs the challenges in restoring fertility status to women with mullerian duct anomalies.

 $\[mm]$ This is an open access article distributed under the terms of the Creative Commons Attribution License (https://creativecommons.org/licenses/by/4.0/) which permits unrestricted use, distribution, and reproduction in any medium, provided the original author and source are credited.

Available online 11-06-2021 *Keywords:* Bicornuate uterus Laparoscopic metroplasty

Mullerian duct anomalies Strassman's metroplasty

1. Introduction

Mullerian duct anomalies are common causes of recurrent abortion and poor pregnancy outcomes. Patients with Mullerian duct anomalies are known to have a higher incidence of infertility, repeated first trimester spontaneous abortions, intrauterine fetal growth retardation, fetal malposition, preterm labor, and retained placenta.^{1,2} The overall prevalence of mullerian duct anomalies among infertile women is said to be 3.5% and among women with history of recurrent abortions, the prevalence is as high as 13%.³

Among the several anomalies constituting mullerian duct anomalies, bicornuate uterus forms a predominant one, with an incidence of 25%. In addition, didelphic uterus also forms an essential component of mullerian duct anomalies, with a prevalence of 11%.³ It has been well-established that presence of these abnormalities results in poor pregnancy outcomes. The incidence of various outcomes of pregnancy among patients with didelphic uterus includes spontaneous abortion (36%), pre term deliveries (23%) and term deliveries (40.6%), while the same for bicornuate uterus includes 37%, 16.4% and 43.3% respectively.³ It is therefore essential to look out

for mullerian duct anomalies in a women with repeated pregnancy losses.

The mainstay in management of bicornuate uterus is surgery. The ability of the Strassman procedure to prolong subsequent gestations in such cases is uncertain, but it has been shown to be effective in a select group who has experienced recurrent pregnancy losses.^{4,5} In this case report, we present a case of recurrent abortions in a patient with bicornuate uterus which was managed surgically with laparoscopic metroplasty.

2. Case Report

A patient with two previous spontaneous first trimester abortions came to our hospital for evaluation for conception. Per vaginal examination showed normal vagina with single cervix and bicornuate uterus. The clinical findings were confirmed by CT evaluation. (Figure 1) The patient was counseled and taken up for laparoscopic metroplasty after obtaining consent from both the patient and her hsuband. Laparoscopic metroplasty with diagnostic hysteroscopy was performed in the early proliferative phase. Antibiotics were administered before the surgery. In the lithotomy position, a diagnostic laparoscopy and hysteroscopy were performed. Hysteroscopy showed the presence of single cervix with

E-mail address: lakmisubburaj@gmail.com (L. Subburaj).

* Corresponding author.

https://doi.org/10.18231/j.ijogr.2021.059 2394-2746/© 2021 Innovative Publication, All rights reserved.

bicornuate uterus with tubal opening in each cornu.

For the laparoscopic metroplasty procedure, a 10-mm trocar was inserted at the palmar point and insufflated with carbon dioxide at a pressure of a 15 mmHg. On direct view, two 5-mm trocars were placed in the right and left lower quadrant of the abdomen. There was no adhesion of the uterus to the bowel or bladder or in the pelvic cavity. The fallopian tubes and ovaries were normal. (Figure 2) At first, a superficial incision was held along the medial aspect of the uterine horns meeting at the base with a bipolar needle. After that an incision deep enough to cut the myometrium was held along the medial aspect of the uterine horns with a monopolar hook. (Figure 3) This incision extended from the superior aspect of each horn near the interstitial region of the fallopian tubes to the inferior aspect of the uterus. The endometrium was exposed. Apposition of the myometrium excluding endometrium was done using interrupted sutures with 2-0 PDS to form a single uterine cavity. (Figure 4)

The post-operative period was uneventful. Patient was given conjugated estrogen for 21 days and medroxyprogesterone for last 10 days for 6 months.

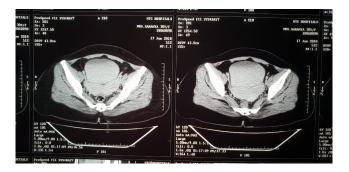

Fig. 1: CT image showing bicornuate uterus

3. Discussion

Metroplastic surgery was described by Strassman in 1952 for class III, IV and V anomalies, and it was subsequently modified and simplified by Jones in 1953 (wedge excision of the septum) and Tompkins in 1962 (incision of the septum).⁶

Laproscopy for the treatment of Bicornuate uterus is a safe option. Initially it was used for diagnostic purpose only but in the hands of skilled surgeons it is considered an alternative to abdominal Strassman metroplasty. The key advantage of laparoscopic procedure is less incidence of adhesion due to minimial tissue handling.⁷ Adhesions are further minimized by use of liquid agents like 4% Icodextrin solution or spraying with hydrogel barriers.⁸ However, good suturing skills are required for ensuring complete hemostasis in laproscopy. Adequate care may be taken to ensure that the myometrial edges are not sutured under tension, as it is prone for hematoma formation. It also increases the chances of necrosis formation in the uterine

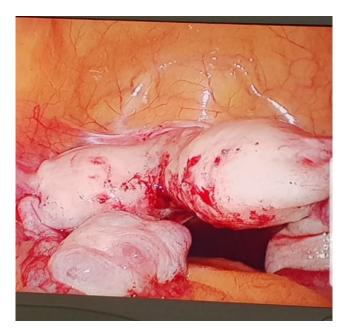

Fig. 2: Laparoscopic view showing bicornuate uterus with two separate horns and tubes

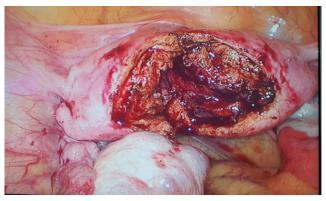

Fig. 3: Opened horns showing myometrium and endometrium

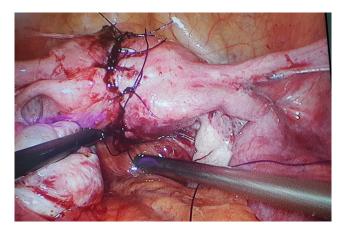

Fig. 4: Interrupted sutures using PDS in second layer

musculature. In this case, patient was not willing for second look laproscopy and therefore it was averted.

Laparoscopic metroplasty may be considered as a therapeutic procedure for bicornuate uterus and didelphic uterus to facilitate pregnancy. However, the performance of scarred uterine musculature during the labor has been questioned in several studies. Elevating intrauterine pressure upto 150 mmHg with a continuous positive pressure flow of 5% dextrose solution was proven to be effective in combating labour.⁹ Although there is an increased chance of scar rupture during late pregnancy, the successful outcomes in terms of full term normal vaginal delivery has been observed in 62.5% of the patients who have undergone laparoscopic metroplasty.¹⁰

4. Conclusion

Laparoscopic metroplasty has been shown to be a safe procedure and with all the additional benefits of minimally invasive surgery it is certainly a viable alternative to conventional open abdominal metroplasty. Despite the controversy in the literature, surgical metroplasty is indicated in symptomatic patients with recurrent poor reproductive outcomes, and laparoscopic metroplasty should almost certainly be the preferred option.

5. Source of Funding

None.

6. Conflict of Interest

The authors declare that there is no conflict of interest.

References

1. Braun P, Grau FV, Pons RM, Enguix DP. Is hysterosalpingography able to diagnose all uterine malformations correctly? A retrospective

study. Eur J Radiol. 2005;53:274-9.

- Saygili-Yilmaz E, Yildiz S, Erman-Akar M, Akyuz G, Yilmaz Z. Reproductive outcome of septate uterus after hysteroscopic metroplasty. *Arch Gynecol Obstet*. 2003;268(4):289–92. doi:10.1007/s00404-002-0378-4.
- Grimbizis GF. Clinical implications of uterine malformations and hysteroscopic treatment results. *Hum Reprod Update*. 2001;7(2):161– 74. doi:10.1093/humupd/7.2.161.
- Lin PC, Bhatnagar KP, Nettleton GS, Nakajima ST. Female genital anomalies affecting reproduction. *Fertil Steril*. 2002;78(5):899–915. doi:10.1016/s0015-0282(02)03368-x.
- Rackow BW, Arici A. Reproductive performance of women with müllerian anomalies. *Curr Opin Obstet Gynecol*. 2007;19(3):229–37. doi:10.1097/gco.0b013e32814b0649.
- Sinha R, Mahajan C, Hegde A, Shukla A. Laparoscopic metroplasty for bicornuate uterus. *J Minim Invasive Gynecol*. 2006;13(1):70–3. doi:10.1016/j.jmig.2005.11.004.
- Stringer NH, Walker JC, Meyer PM. Comparison of 49 laparoscopic myomectomies with 49 open myomectomies. J Am Assoc Gynecol Laparosc. 1997;4(4):457–64. doi:10.1016/s1074-3804(05)80039-8.
- 8. Pisat S, Tas B, Herendael B. Laparoscopic Strassman's metroplasty for bicornuate uterus. *Gynecol Surg.* 2009;6(2):153–8. doi:10.1007/s10397-008-0463-1.
- Alborzi S, Asadi N, Zolghadri J, Alborzi S, Alborzi M. Laparoscopic metroplasty in bicornuate and didelphic uteri. *Fertil Steril.* 2009;92(1):352–5. doi:10.1016/j.fertnstert.2008.04.025.
- Raga F, Bauset C, Remohi J, Bonilla-Musoles F, Simon C. Pellicer A Reproductive impact of congenital Mullerian anomalies. *Hum Reprod.* 1997;12:2277–81.

Author biography

Lakshmi Subburaj, Consultant, Gynecologist and Laparoscopic Surgeon

K Rajkumar, Consultant Surgical Gastroenterologist

Cite this article: Subburaj L, Rajkumar K. Laparoscopic metroplasty for bicornuate uterus – A case report. *Indian J Obstet Gynecol Res* 2021;8(2):279-281.