Content available at: https://www.ipinnovative.com/open-access-journals

Indian Journal of Orthopaedics Surgery

Journal homepage: www.ipinnovative.com

OWNI OWNI

Original Research Article

Outcome of active mobilization after tendon repair: A study in a tertiary care centre

Samudrala Sreenivas¹, Siliveru Rajesh Kumar^{1,*}, Ashwin Kasturi¹

¹Dept. of Orthopaedics, RVM Institute of Medical Sciences and Research Center, Siddipet, Telangana, India



ARTICLE INFO	A B S T R A C T
Article history: Received 19-05-2020 Accepted 09-06-2020 Available online 19-09-2020	Introduction: An injury to the hand will cause a massive deterioration of the regular function. The most affected areas are the fingers. Following the tendon repair, it is important to mobilize the hand at the earliest to stimulate the healing process as well as reduce adhesions. Materials and Methods: The primary repair was done for the patients under general anesthesia with terminate earted within 6.8 hours of the injury. Affect 24 hours of supervise the healing to the democed
<i>Keywords:</i> Tendon repair Active mobilization Passive mobilization	 tourniquet control within 6-8 hours of the injury. After 24 hours of surgery, rehabilitation for the damaged fingers were done, which involved active mobilization of the fingers with active flexion initially and then further passive flexion, according to Kleinert's regimen. Results: In the 30 patients in the study, 80% of them were males and 20% were females. The predominant active mobilization scores according to the Louisville scores was good in 62.3% of the cases, while it was excellent in 17.4% of the cases. 13% of the patients and 7.2% of the patients had fair and poor scores respectively
	Conclusion: Early active mobilization with passive extension as per Kessler's technique is a very useful method for the recovery of the muscle strength and movement of the tendon after repair.
	© 2020 Published by Innovative Publication. This is an open access article under the CC BY-NC license (https://creativecommons.org/licenses/by-nc/4.0/)

1. Introduction

Hand is one of the most active part of our body and one of the most used part in our normal daily life. For the proper functioning of the hand, an integrity of the bones, tendons and neurovascular system is very essential. Due to its regular use, the hand is normally exposed to injuries.¹ In case of an injury to the hand, there will be a massive deterioration of the regular function.² Injuries to the hand are estimated to account for 1/5th of the patient population in the casualty, with 1-2% of them having tendon lacerations.^{3,4} These lacerations normally occur closer to the skin and may be due to injuries due to glass cuts, knives, sharp objects injuries or crushing injuries. Most of the times, this occurs in the lower socioeconomic status. The most affected areas are the fingers. The patient experiences pain and is unable to bend fingers with a lot of swelling.⁵ Zone 2 of the hand is referred to as the 'no man's land' as this area is difficult to treat and restore normal function. Some of the major obstacles are scarring, formation of adhesion and stiffness.⁶⁻⁹

Following the tendon repair, it is important to mobilize the hand at the earliest to stimulate the healing process as well as reduce adhesions.^{10–13} One of the methods of mobilizations was by extension – passive flexion mobilization, with the help of a dynamic traction splint.¹⁴ However, a flexion contracture may develop which is usually caused due to poor differential gliding of the profundus tendons and the superficialis in the Zone 2, resulting in adhesion formation. This is supposed to be resolved using the active mobilization of the finger as it provides differential gliding between the two tendons in a normal manner.¹⁵

* Corresponding author. E-mail address: drsilverurajesh@gmail.com (S. R. Kumar). We had in this study, assessed the effectiveness of active mobilization after a tendon repair.

https://doi.org/10.18231/j.ijos.2020.045 2395-1354/© 2020 Innovative Publication, All rights reserved.

2. Materials and Methods

This prospective study was performed by the Department of Orthopaedics in RVM institute of medical sciences and research center from Sep 2019 to April 2020, on 30 patients between the ages 10-75 years. The nature of the study was thoroughly explained to the patients and informed consent was taken from all of them. Those who were not willing to be included into the study were excluded. All the patients included had unilateral injuries to the flexor tendons of the hands in all the zones. Injuries needing finger replantations and extensor tendon injuries were excluded from the study. The primary repair was done for the patients under general anesthesia with tourniquet control within 6-8 hours of the injury as far as possible, where the wound was clean. In case where there was a possible infection or the patient had come tot the hospital late, delayed primary repair was done. The delayed primary repair involved the debriment of the wound with antibiotics to prevent further infection before the surgery.

The wounds were opened to retrieve the retracted tendons. Zone 2 wounded were opened with a palmar zigzag incision mostly or with the modified Brunner lateral incision. The pulleys were not excised after opening the flexor sheath to facilitate the repair. The damaged pulleys were repaired using polypropylene 6-0 suture.

In case of zone 3-5 repair, lazy S or L incisions were made to cut the tendons and end to end repairs were done of the cut ends with polypropylene 3-0 or 4-0 sutures. The cut nerves were repaired using 6-0 or 8-0 sutures as required under loupe magnification. There was no vascular repair done in any of the cases.

After 24 hours of surgery, rehabilitation for the damaged fingers were done, which involved active mobilization of the fingers with active flexion initially and then further passive flesion, according to Kleinert's regimen.¹⁴ In the case of nerve repair, 5^0 palmar extension was done and in case of ulnar nerve damage, the metacarpopharyngeal joint was kept at 90^0 flexion.

The rehabilitation protocol that was used was Kleinert's regimen,¹⁴ Elastic bands are applied to all the fingers of the injured hand and extended from the volar aspect to the nails. A dorsal splint is added on the wrist, with $0^{0}-5^{0}$ dorsoflexion and a 70^{0} metacarpopharyngeal joint flexion and fill IP extension. However as mentioned earlier, a different protocol was observed in case of ulnar nerve damage. The supination and pronation of the shoulder and elbow was also done along with the flexion and extension of the fingers. After the tension of the elastic bands were removed, active extension of all the fingers was done without much force. With the other hand, the fingers were flexed passively. This was done 10 times, 3 times in a day. After 4-8 weeks, the elastic bands were removed and the splint was removed during the exercised and scar mobilization was done. The exercises to the wrist, shoulder

and elbow were continued. As above, these exercises were done 3 times a day, 10 times each time.

For the rehabilitation protocol, the flexor digitorum profundus of all the fingers were blocked and isolated function of flexor digitorum superficialis was done. Similarly, the FDS of all the fingers was blocked amd the isolated contraction of FDP was done. A fist was done with all the fingers and then extended to the full extent. In case of the PIP joint contracture, passive stretching was done at the volar splint with the help of cotton padding. To keep the hand supple, passive overflextion and extension of the digits was done.

After 8 m- 12 weeks, power grip was allowed and ball exercises was done using the ball 5 times in each session, 3 times a day. Light work such as holding items, fook drink, buttons etc were resumed. The shoulder and elbow exercises were aggressive at this time. They patients were also asked to refrain from heavy work. After 12-14 weeks, the splints were completely removed and the patient resumed his daily work routine. The klenght and the duration of the hand exercises was further increased to 50 times per session.

The lag in flexion was measured as the pulp to palm distance and the extension lag as the amount of extension in comparison to the normal digits. The active and the mobilization extent was measures as the Total Active Motion (TAM) score and grading was done according to Luoiseville system of Lister.¹⁴

3. Results

In the 30 patients in the study, 69 digits were affected. 24 (80%) of them were males and 6 (20%) were females (Figure 1).

17 (56.67%) of them had injuries in their left hand and 10 (33.33%) of them had in their right hand and 3 (10%) had in both (Figure 2).

Out of the 69 digits involved, 2 occurred in zone 1, 19 of them occurred in Zone 2, 12 in zone 3, 9 in zone 4 and 27 in zone 5 (Figure 3).

Among the digits that were involved, 3 of the injuries were in the thumb, 10 were the index fingers, 21 involved were the middle finger, 26 were the ring fingers and 9 were the little fingers (Figure 4).

Excellent results were observed in the ring and the middle fingers. The flexion lag in this case was about 1cm or less as seen in 14 out of 26 cases in the ring finger and 13 out of 21 cases in the middle finger affected patients. Lower results were observed in the thumb and little fingers, with the flexion lag of < 1cm seen in 2 and 4 patients respectively. >3cm flexion lag was seen in 2 patients in the ring finger and in 1 patient only on the middle finger affected persons (Figure 5).

Extension laf of less than 15 cm was seen in 17 patient who were treated for tendon repair in the middle finger, while it was 11 of the patients with middle finger affected

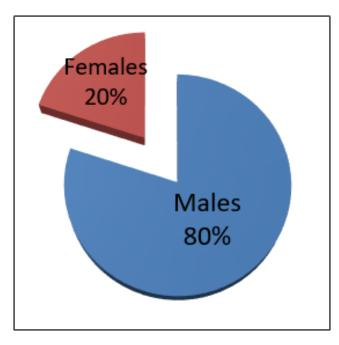

Fig. 1: Sex wise division of the patients

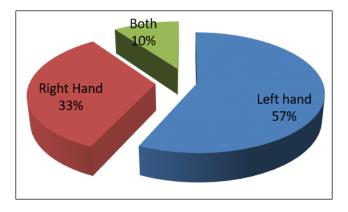

Fig. 2: Hand where injury occured

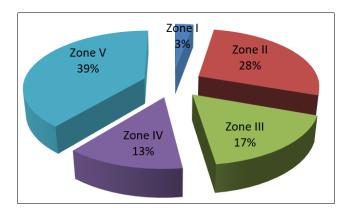

Fig. 3:

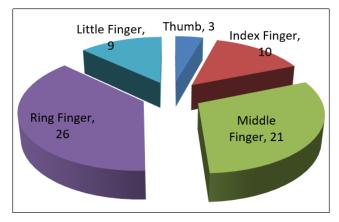

Fig. 4: No of injured digits

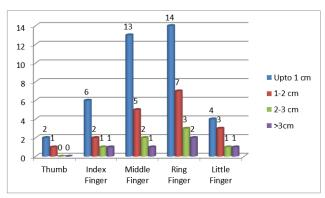

Fig. 5: Flexion lag of the digits

tendons. 5 each of the index and little finger affected patients and 2 with thumb affected patients showed an extension lag of <15cms. While, > 45cm lag was seen in 2 patients in the middle finger, 1 each in index, spring and little finger affected persons (Figure 6)

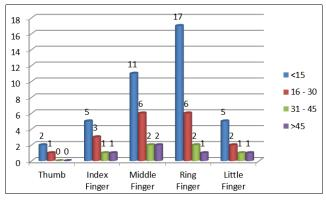

Fig. 6: Extension lag

The predominant active mobilization scores according to the Louisville scores was good in 43 (62.3%) of the cases, while it was excellent in 12 (17.4%) of the cases. 9 (13%)

of the patients and 5 (7.2%) of the patients had fair and poor scores respectively (Figure 7).

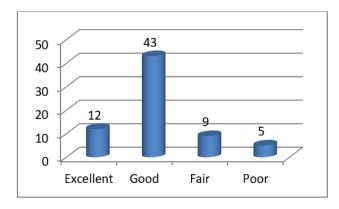

Fig. 7: Louisville scores

4. Discussion

Most of the affected people in our study were males maybe most of the manual labour is also done by them only especially those which involves sharp instruments. Out of the 30 patients enrolled in our study 24 (80%) of them were males and most of them belonged to the working class. A study by Saini et al also observed a predominance of males in a similar study.¹⁶

Flexor tendon injuries are one of the most common injuries of the hand. This is very common among the younger male population as they are the ones with heavy manual labour using their hands.

The treatment for this is very frustrating to the treating surgeon as there are great chances of malformation and adhesions resulting in lower functional motion. This it is very important to start the mobilization exercises as early as possible. The most useful method of early mobilization is the Kleinert's type of traction with active extension and passive flexion mobilization. In the case of poor differential gliding, there may be formation of adhesions which may hinder the recovering process. Passive mobilization alone cannot overcome the lack of the differential gliding.^{15,17} For the passive gliding of these flexor tendons, extension of the interphalangeal joints must be maximum. When properly performed, the results are bound to be good, with little complications. $^{15,17-21}$ This along with the active mobilization further helps in the gliding of the flexor tendons and improves the muscle strength and tone.

In our study too, 43 out of the 69 (62.3%) digits shows good results with active flexion and passive extension, with 12 (17.4%) results being excellent. A long term study by Riaz et al showed 70-80% of the patients to have excellent or good results. After 10 years, 94% of the patients had a good grip strength and moved from good to excellent results.²² A study by Hung et al also demonstrated a good to excellent

strength recovery of the hand in 75% of the patients in their study.²³ The results also depend on the delay in the repair of the tendon. The delay tine leads to better repair, shorter rehabilitation time, lesser adhesion formation and better healing rate.²⁴ A six month period is considered to be the minimum period before the consideration of tenolysis and complete motion. In a multicentral study by Chow et al, excellent results were observed for the zone 2 tendon injuries, with rubber band traction.²⁵

In the first 4-8 weeks, the active movements of the tendons gerenate the muscle strength and this is chiefly attributed ti the neural responses and their adaptations to the motor learning and improved coordination. The motor units which are recruited in this case are increased in number resultin in the increased rate of action and synchronized firing.²⁶ A reduction in the active mobilization would result in the loss of strength, atrophy and increased amount of connective tissue formation.²⁷

In our study, there were no cases of tendon rupture as a complication of the healing process. In some of the studies, this is known to occur, due to unconscious strong gripping with the injured finger, either due to stupidity or during sleep. To overcome, this, during sleep, a resting splint platform is kept to dissuage the fingers to extend during sleep. This splint may be removed while the patient is awake to move the fingers.²³ The rupture rate was found to be around 4.5% in patients who underwent passive mobilization and 4.4% in the patients with active mobilization in a study by Trumble et al.²⁸ In another study by Abdel Sabour et al, 6.25% in active group and 10% in passive group showed rupture rate. This difference was not significant.²⁹

5. Source of Funding

None.

6. Conflict of Interest

None.

7. Conclusion

Early active mobilization with passive extension as per Kessler's technique is a very useful method for the recovery of the muscle strength and movement of the tendon after repair. This reduces the ruptures of the tendon as well as the formation of adhesions.

References

- Schöffl V. Tendon injuries of the hand. World J Orthop. 2012;3(6):62– 9.
- Nasab NSAM, Seyes RS, Saeidian H, Emami. Finctional outcome of flexor tendon repair od the hand at Zone 5 and post operative early mobilization of the fingers. *Pak J Med Sci.* 2013;29(1):43–6.
- Lexer E. Die Verwerthung der freien sehnentransplantation. Archiv Klin Chir. 1912;98:818–25.

- Frazier WH, Miller M, Fox RS, Brand D, Finseth F. Hand injuries: Incidence and epidemiology in an emergency service. J Am Coll Emerg Physicians. 1978;7(7):265–8.
- Griffin M, Hindocha S, Jordan D, Saleh M, Khan W. An Overview of the Management of Flexor Tendon Injuries. *Orthop J*. 2012;6(1):28– 35.
- 6. Harmer TW. Tendon suture. Boston Med Surg J. 1917;177:808-10.
- 7. Kirchmayr L. Zur Technik der Sehnennaht. Zentralbl Chir. 1917;40:906–7.
- Lahey FH. A tendon suture which permits immediate motion. *The Boston Medical and Surgical Journal*. 1923;188(22):851–2.
- Bunnel S. Repair of tendons in the fingers and description of two new instruments. Surg Gynaecol Obstet. 1918;126:103–10.
- Gelberman RH, Berg JSV, Lundborg GN, Akeson WH. Flexor tendon healing and restoration of the gliding surface. An ultrastructural study in dogs. *JBone Joint Surg.* 1983;65(1):70–80.
- MacMillan M, Sheppard JE, Dell PC. An experimental flexor tendon repair in zone II that allows immediate postoperative mobilization. J Hand Surg. 1987;12(4):582–9.
- Hitchcock TF, Light TR, Bunch WH, Knight GW, Sartori MJ, Patwardhan AG, et al. The effect of immediate constrained digital motion on the strength of flexor tendon repairs in chickens. *J Hand Surg.* 1987;12(4):590–5.
- Matthews J. Early mobilisation after flexor tendon repair. J Hand Surg. 1989;14(4):363–7.
- Lister GD, Kleinert HE, Kutz JE, Atasoy E. Primary flexor tendon repair followed by immediate controlled mobilization. *J Hand Surg Am.* 1977;2(6):441–51.
- Hagberg L, Selvik G. Tendon excursion and dehiscence during early controlled mobilization after flexor tendon repair in zone II: An x-ray stereophotogrammetric analysis. *J Hand Surg Am.* 1991;16(4):669– 80.
- Saini N, Kundnani V, Patni P, Gupta SP. Outcome of early active mobilization after flexor tendons repair in zones II-V in hand. *Indian J Orthop*. 2010;44(3):314–21.
- Silfverskiold KL, May EJ, Tornvall AH. Flexor digitorum profundus tendon excursions during controlled motion after flexor tendon repair in zone II: a prospective clinical study. *J Hand Surg Am.* 1992;17:122– 31.
- May EJ, Silfverskiöld KL, Sollerman CJ. The correlation between controlled range of motion with dynamic traction and results after flexor tendon repair in zone II. J Hand Surg Am. 1992;17(6):1133– 9
- Silfverskiöld KL, May EJ, Oden A. Factors affecting results after flexor tendon repair in zone II: A multivariate prospective analysis. *J Hand Surg.* 1993;18(4):654–62.
- Duran RJ, Coleman CR, Nappi JR, Klerekoper LA. Management of flexor tendon lacerations in zone 2 using controlled passive motion postoperatively. In: Hunter JM, Schneider LH, Mackin EJ, Callahan

AD, editors. Rehabilitation of the hand; 1990. p. 410-3.

- Gerbino PG, Saldana MJ, Westerbeck P, Schacherer TG. Complications experienced in the rehabilitation of zone I flexor tendon injuries with dynamic traction splinting. *J Hand Surg Am.* 1991;16(4):680–6.
- Riaz M, Hill C, Khan K, Small JO. Long Term Outcome of Early Active Mobilization Following Flexor Tendon Repair in Zone 2. J Hand Surg. 1999;24(2):157–60.
- Hung LK, Pang KW, Yeung P, Cheung L, Wong J, Chan P. Active mobilization after flexor tendon repair: comparison of results following injuries in the zone 2 and other zones. *J Ortho Surg.* 2005;13(2):158–63.
- Viinikainen A, Göransson H, Ryhänen J. Primary Flexor Tendon Repair Techniques. Scand J Surg. 2008;97(4):333–40.
- Chow JA, Thomes LJ, Dovelle S, Monsivais J, Milnor WH, Jackson JP. Controlled motion rehabilitation after flexor tendon repair and grafting. A multi-centre study. *J Bone Joint Surg.* 1988;70-B(4):591–5.
- Carrie, Hall M, Brody LT. Therapeutic Exercise Moving Towards Function; 1999.
- Prakash N, Lal RK, Parmar S. Comparative evaluation of early passive mobilization and early active mobilization in post repair flexor tendon injuries zone 2 and 3 of hand. *Int J Health Sci Res.* 2017;7(7):129–33.
- Trumble TE, Vedder NB, Seiler JG, Hanel DP, Diao E, Pettrone S. Zone-II Flexor Tendon Repair: A Randomized Prospective Trial of Active Place-and-Hold Therapy Compared with Passive Motion Therapy. J Bone Joint Surg Am. 2010;92(6):1381–9.
- ASabour HM, Labib A, Sallam AA, Elbanna M. Comparative study between early active and passive rehabilitation protocols following two-strand flexor tendon repair: can two-strand flexor tendon repair withstands early active rehabilitation? *Egypt Rheumatol Rehabil.* 2018;45(4):125–32.

Author biography

Samudrala Sreenivas Assistant Professor

Siliveru Rajesh Kumar Assistant Professor

Ashwin Kasturi Professor

Cite this article: Sreenivas S, Kumar SR, Kasturi A. Outcome of active mobilization after tendon repair: A study in a tertiary care centre. *Indian J Orthop Surg* 2020;6(3):242-246.